

Figure 1a: Angiographic image of the occluded LAD aneurysm.



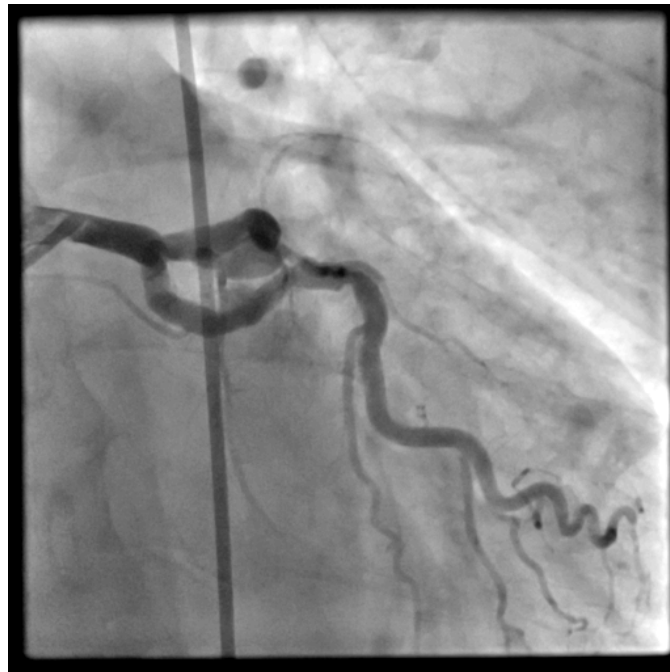

Figure 1b: Angiographic image of the patent RCA aneurysm.



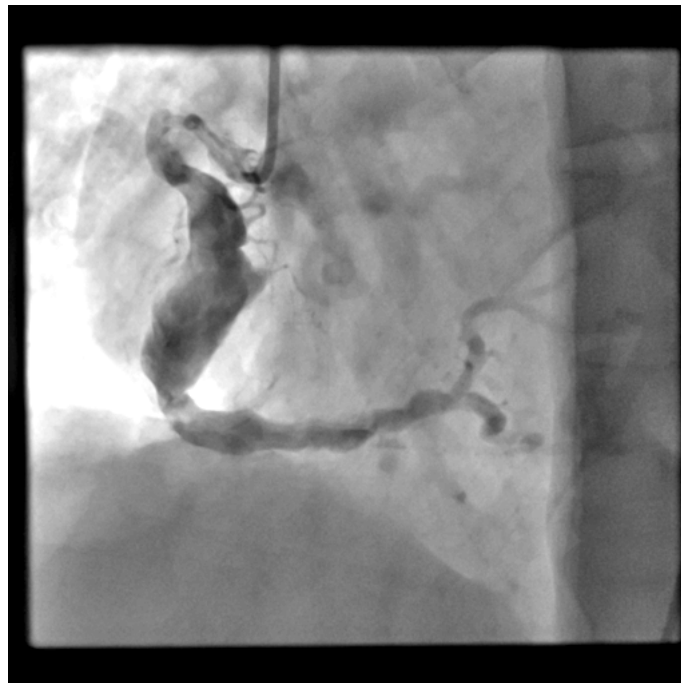

Figure 2: 3D reconstruction of post coronary artery bypass grafting CT coronary arteries, detailing both saphenous vein grafts and the native coronary artery aneurysms 9 months post his cardiac surgery.

