

Figure 1: Photograph of the patient's right lower limb demonstrating multiple ulcers consistent with small vessel vasculitis. Several smaller lesions that were consistent with palpable purpura are seen on the lower medial aspect. *Photo with consent from patient.*



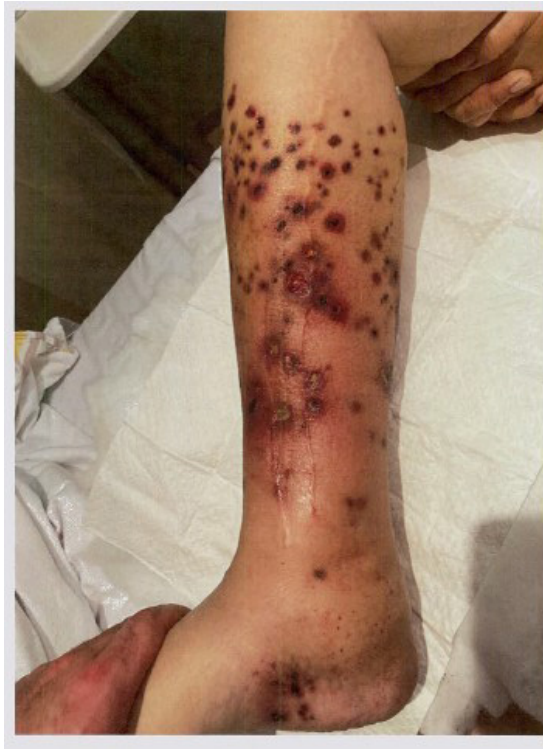

Figure 2: Punch biopsy of skin demonstrating neutrophil fragmentation and fibrinoid necrosis of the blood vessel walls consistent with leukocytoclastic vasculitis. The encircled section demonstrates keratinocytes below a small vesicle with viral inclusions, in keeping with herpetic infection. Image used with permission from *Pathlab Tauranga*.

