

Figure 1: Grim Reaper appearance within radiograph of atlas bone of the neck.

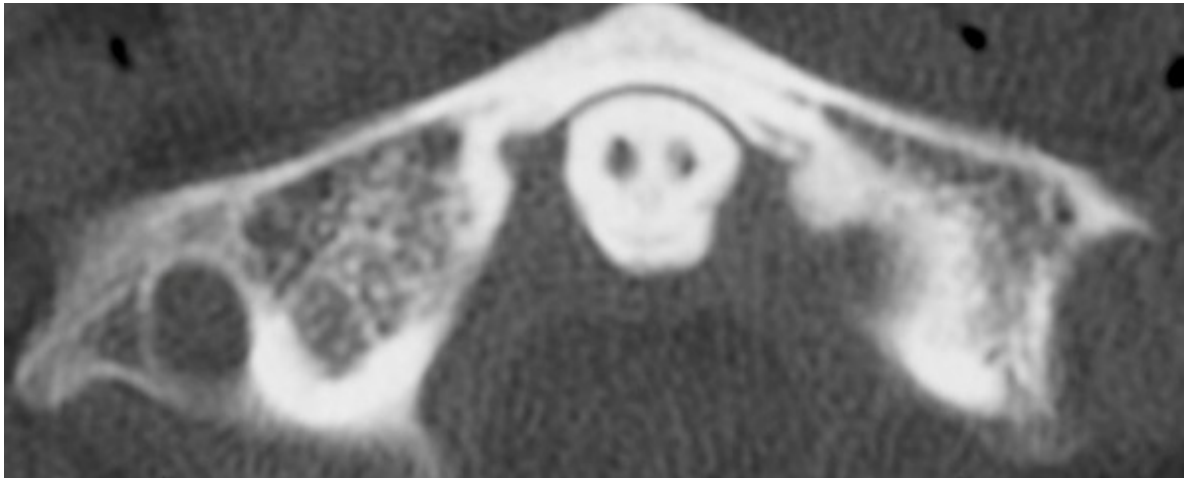

Figure 2: Zoomed-in Grim Reaper appearance within radiograph of atlas bone.

